

Framewise multi-echo distortion correction for superior functional MRI

Andrew N. Van^{1,2*}, David F. Montez^{2,3}, Timothy O. Laumann³,
Vahdeta Suljic², Thomas Madison^{4,5}, Noah J. Baden², Nadeshka
Ramirez-Perez², Kristen M. Scheidter², Julia S. Monk², Forrest I.
Whiting², Babatunde Adeyemo², Roselyne J. Chauvin², Samuel
R. Krimmel², Athanasia Metoki², Aishwarya Rajesh⁶, Jarod L.
Roland⁷, Taylor Salo⁸, Anxu Wang^{2,9}, Kimberly B. Weldon⁵,
Aristeidis Sotiras^{6,10}, Joshua S. Shimony⁶, Benjamin P. Kay²,
Steven M. Nelson^{5,11}, Brenden Tervo-Clemmens^{5,12}, Scott A.
Marek⁶, Luca Vizioli¹³, Essa Yacoub¹³, Theodore D.
Satterthwaite⁸, Evan M. Gordon⁶, Damien A. Fair^{4,5,11}, M.
Dylan Tisdall¹⁴, Nico U.F. Dosenbach^{1,2,6,15}

^{1*}Department of Biomedical Engineering, Washington University in
St. Louis, MO 63130.

²Department of Neurology, Washington University School of Medicine,
St. Louis, MO 63110.

³Department of Psychiatry, Washington University School of Medicine,
St. Louis, MO 63110.

⁴Institute of Child Development, University of Minnesota Medical
School, Minneapolis, MN 55455.

⁵Masonic Institute for the Developing Brain, University of Minnesota
Medical School, Minneapolis, MN 55455.

⁶Department of Radiology, Washington University School of Medicine,
St. Louis, MO 63110.

⁷Department of Neurosurgery, Washington University School of Medicine,
St. Louis, MO 63110.

⁸Lifespan Informatics and Neuroimaging Center (PennLINC), Perelman
School of Medicine, University of Pennsylvania, Philadelphia, PA, 19104.

⁹Division of Computation and Data Science, Washington University
School of Medicine, St. Louis, MO 63110.

¹⁰Institute for Informatics, Data Science & Biostatistics, Washington
University School of Medicine, St. Louis, MO 63130.

¹¹Department of Pediatrics, University of Minnesota Medical School,
Minneapolis, MN 55455.

¹²Department of Psychiatry & Behavioral Sciences, University of
Minnesota Medical School, Minneapolis, MN 55455.

¹³Center for Magnetic Resonance Research, University of Minnesota
Medical School, Minneapolis, MN 55455.

¹⁴Department of Radiology, Perelman School of Medicine, University of
Pennsylvania, Philadelphia, PA 19104.

¹⁵Department of Pediatrics, Washington University School of Medicine,
St. Louis, MO 63110.

*Corresponding author(s). E-mail(s): vanandrew@wustl.edu;

Abstract

Functional MRI (fMRI) data are severely distorted by magnetic field (B0) inhomogeneities which currently must be corrected using separately acquired field map data. However, changes in the head position of a scanning participant across fMRI frames can cause changes in the B0 field, preventing accurate correction of geometric distortions. Additionally, field maps can be corrupted by movement during their acquisition, preventing distortion correction altogether. In this study, we use phase information from multi-echo (ME) fMRI data to dynamically sample distortion due to fluctuating B0 field inhomogeneity across frames by acquiring multiple echoes during a single EPI readout. Our distortion correction approach, MEDIC (Multi-Echo DIstortion Correction), accurately estimates B0 related distortions for each frame of multi-echo fMRI data. Here, we demonstrate that MEDIC's framewise distortion correction produces improved alignment to anatomy and decreases the impact of head motion on resting-state functional connectivity (RSFC) maps, in higher motion data, when compared to the prior gold standard approach (i.e., TOPUP). Enhanced framewise distortion correction with MEDIC, without the requirement for field map collection, furthers the advantage of multi-echo over single-echo fMRI.

Keywords: Distortion Correction, fMRI, Multi-Echo

1 Introduction

Functional MRI (fMRI) data acquired using echo planar imaging (EPI) sequences are prone to local image distortions due to magnetic field inhomogeneities (B0) arising from differences in magnetic susceptibility, particularly across air-tissue interfaces [1]. The orbitofrontal and inferior temporal cortices suffer the largest distortion due to their proximity to the sinuses, mastoids, and ear canals [2], but distortion is present to varying degrees across the brain. The presence of local image distortion is particularly problematic for functional connectivity (FC) and task fMRI analyses, which rely on accurate co-registration of functional and anatomical data. Image distortion degrades the performance of registration algorithms used to align functional data to anatomical data and prevents accurate spatial localization of anatomical features in fMRI studies [3, 4].

To correct geometric distortions in fMRI data, dedicated field map scans are acquired before fMRI acquisitions to estimate the B0 field inhomogeneity [5, 6]. However, such static distortion correction approaches are vulnerable to head motion [7] and represent only a snapshot of the field inhomogeneities. Head movement during fMRI is notorious for introducing significant noise and systematic artifacts into the data [8]. In the context of susceptibility artifact correction, head position and motion will compromise the accuracy of the field map data, rendering distortion corrections inaccurate. Distortion corrections estimated from separately-collected field maps are accurate only so long as the participant's head remains in the same position they were in when the field map was collected. This is because rotations about axes orthogonal to the main magnetic field (i.e., through-plane rotations, when slices are defined axially) change the susceptibility induced inhomogeneities in the B0 magnetic field [9] and thus the degree of distortion in the fMRI data. Thus, a distortion correction method that is robust to head motion and position would greatly benefit fMRI, particularly where motion may be related to phenomena of interest [10].

Multi-echo fMRI (ME-fMRI) has been shown to have several advantages for BOLD signal detection relative to single-echo sequences [11]. By combining data across echoes, ME-fMRI increases BOLD signal sensitivity, particularly to regions that have significant signal dropout at typical single-echo times [12]. Further, multiple echo times allows modeling and separation of neurobiologically relevant fMRI signals from physiological and physics-related artifacts [13, 14]. These features of ME-fMRI have been shown to improve reliability of RSFC estimation, especially in clinically relevant subcortical brain regions like the subgenual cingulate, basal ganglia, and cerebellum [15]. The improved reliability is attributed to greater signal-to-noise ratio (SNR), enabling more rapid and precise mapping of the brain.

fMRI data are complex signals composed of magnitude and phase components, where magnitude images at each TR are typically used to evaluate temporal changes in BOLD contrast via $T2^*$. However, ME-fMRI phase data from each TR provides spatial and temporal information about magnetic field variations. By measuring the difference in phase between echoes in ME-fMRI data, the B_0 field inhomogeneity can be estimated as the slope of the linear relationship between phase and echo time [5]. Since phase information can be acquired at every TR, a frame-by-frame measure of the B_0 field inhomogeneity can be estimated, allowing for more accurate, motion-robust, framewise correction of susceptibility distortion in ME-fMRI data. Frame-wise distortion correction in ME-fMRI also eliminates the need for separate field map acquisitions, which are required for static distortion correction.

Capitalizing on the recent surge in ME-fMRI usage, we built an easy-to-use, precise method for dynamic, frame-wise distortion correction. Here we describe our open-source, high-speed Multi-Echo DIstortion Correction (MEDIC) algorithm for correcting susceptibility distortions in fMRI data. Comparisons of MEDIC against a current gold standard method, which uses a single static B_0 estimation and correction (TOPUP) [6], demonstrate its superiority, especially in the presence of head motion.

2 Results

118

2.1 MEDIC captures magnetic field changes due to head motion

119

120

Changes in the B0 magnetic field due to head motion are primarily attributable to the shifting position of susceptibility sources relative to the main magnetic field. Unlike traditional static field map methods, MEDIC field maps capture these dynamic alterations in a framewise manner. To demonstrate the efficacy of MEDIC in capturing magnetic field changes due to motion, we collected data while a participant rotated their head about each of the cardinal axes, in addition to acquiring data in a neutral head position. Dynamic field maps were then extracted from the phase information of the resulting scans using MEDIC. The difference between field maps acquired in the neutral and rotated head positions was subsequently calculated (Neutral - Rotation). Average and standard deviation motion parameters for each head position are documented in Supplemental Table 1.

121

122

123

124

125

126

127

128

129

130

131

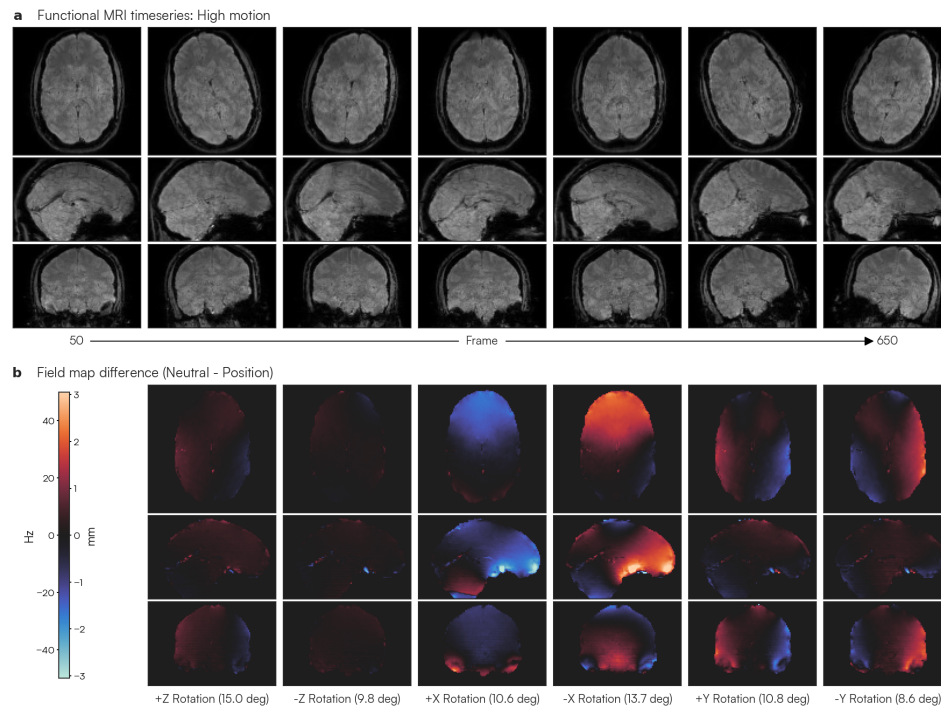

Fig. 1 Changes in main magnetic field (B0) inhomogeneity due to head rotation. To assess the effects of head motion on the B0 magnetic field, the participant rotated their head about each of the three cardinal axes: rotations about the (z) slice axis (i.e. yaw), rotations about the (x) readout axis (i.e. pitch), and rotations about the (y) phase encoding axis (i.e. roll). Each rotated head position was held for 100 frames (~3 minutes). (a) Selected images from the fMRI time series as the participant rotates their head about each axis (700 frames: ~20 minutes). (b) Field maps for each rotated head position were computed using MEDIC and compared to the MEDIC field map computed in the neutral (i.e. no rotation) head position. The average magnitude of rotation about each major axis is listed for each column and corresponds to each rotated head position in (a). Warmer colors indicate an increase in the B0 inhomogeneity and a voxel shift that is more posterior than the neutral position, while cooler colors indicate the opposite.

As the participant rotated their head relative to the neutral resting head position, we observed changes in the B0 field estimated from the framewise field maps (Figure 1 and Supplementary Videos 1-6). To measure the change in B0 inhomogeneity due to head motion, the field maps for each head rotation were rigid-body realigned to the

neutral head position and the difference was computed (Neutral - Rotation). Exemplar frames of the acquired data show the participant rotating their head along each of the cardinal axes in the scanner throughout the time series (Figure 1a). We found that rotations about the slice direction (Z-axis) led to small changes in the field map (Figure 1b). In contrast, rotations about the readout (X-axis) and phase encoding (Y-axis) directions caused significant changes in the field map (Figure 1b), suggesting that MEDIC-derived field maps are sensitive to changes in the B0 field due to motion. For the particular ME-fMRI sequence used, for every change of 10 Hz in the B0 field, each voxel is displaced by ~0.6 mm. For rotations about the slice direction, we observed similar, but small, spatial patterns in the field map difference as in rotations about the phase encoding direction. We largely attribute these similarities to the small Y-axis rotations present in the Z-axis rotation data (Supplemental Table 1).

2.2 MEDIC dynamic distortion correction reduces the impact of head motion on functional connectivity estimates

To assess the effects of these changes on resting-state functional connectivity (RSFC) analyses, as well as the ability for MEDIC to mitigate these B0 field change effects, we compared the functional connectivity maps of data derived from this head motion study to a low motion dataset from the same participant. These data were preprocessed (see Methods) and distortion corrected separately using both MEDIC and FSL TOPUP, the current gold standard in distortion correction. A separately acquired field map scan in the neutral head position (Frame 50, Figure 1a) was used for TOPUP distortion correction, reflecting a typical data acquisition experiment of a single field map acquisition at the beginning of a functional scan (See Supplemental Fig. 1). Both MEDIC and TOPUP preprocessed data were projected to the surface. Functional connectivity maps were computed from seeds in the dorso-lateral prefrontal cortex (DLPFC), the extrastriate visual cortex, and the somato-cognitive action network

(SCAN) region of primary motor cortex [16]. To assess the effectiveness of distortion correction, the quality of these maps were evaluated by comparing them to a large, low-motion dataset from the same participant, processed with TOPUP.

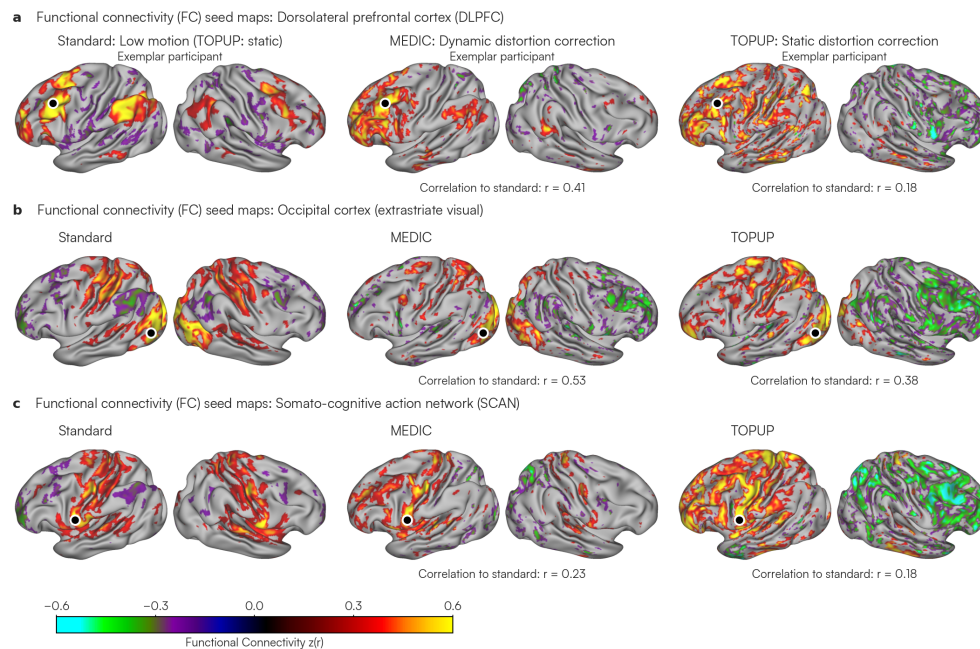

Fig. 2 Comparison of dynamic (MEDIC) and static (TOPUP) distortion correction in high motion data. To compare the effects of each distortion correction method (MEDIC vs. TOPUP) on high motion data (700 frames: ~20 minutes), the data were otherwise processed identically. On the left most column, a low motion dataset (5100 frames: ~150 minutes) of the same participant processed using TOPUP was used as a reference for comparison. Middle and right columns show the resulting resting-state functional connectivity maps for high motion data processed with each distortion correction method (see Supplemental Fig. 1 for the TOPUP field map used) and Fisher-z transformed. Seeds in (a) DLPFC, (b) occipital cortex, and (c) somato-cognitive action network (SCAN), were placed to review the effectiveness of correction and are marked by a black dot. Correlations between the standard (low motion data) and MEDIC/TOPUP (high motion data) in each seed are displayed under each seed map. Seed maps are thresholded to only display connectivity values above $|r| > 0.25$ for easier visualization.

The exemplar seed maps show that high motion MEDIC corrected data were more similar to the low motion data than TOPUP corrected high motion data, despite the low motion (gold standard) data being processed with TOPUP (Figure 2). Greater improvement in similarity to the low motion data was observed in DLPFC and occipital cortex (Figure 2a,b) compared to SCAN (Figure 2c). We observed that the mean correlation between high-motion MEDIC-corrected seed maps and low-motion seed maps was $R = 0.35$ (SD: 0.16). In contrast, the mean correlation between high-motion TOPUP-corrected seed maps and low-motion data was $R = 0.32$ (SD: 0.15). Using a two-tailed paired t-test, we found this difference to be statistically significant (two-tailed paired $t = 64.13$; $p < 0.001$; $df = 59411$), indicating that MEDIC corrected data is more similar to low motion corrected data and has greater robustness to head motion.

2.3 MEDIC dynamic distortion correction improves functional connectivity in pediatric populations

Uncorrected geometric distortion introduces participant-to-participant variability in RSFC structure. We reasoned that improved distortion correction would produce individual RSFC estimates that align more closely with a group average. To accomplish this, we compared MEDIC and TOPUP distortion-corrected FC maps to gold-standard group-averaged data, processed with TOPUP (ABCD Study; $N = 3,928$) [17]. We used our Adolescent dataset containing repeated-sampling precision ME-fMRI data from 21 participants (9-12 years old, 8M, 13F), with a total of 185 runs. These ME-fMRI data were preprocessed with both MEDIC and TOPUP for resting-state functional connectivity analyses.

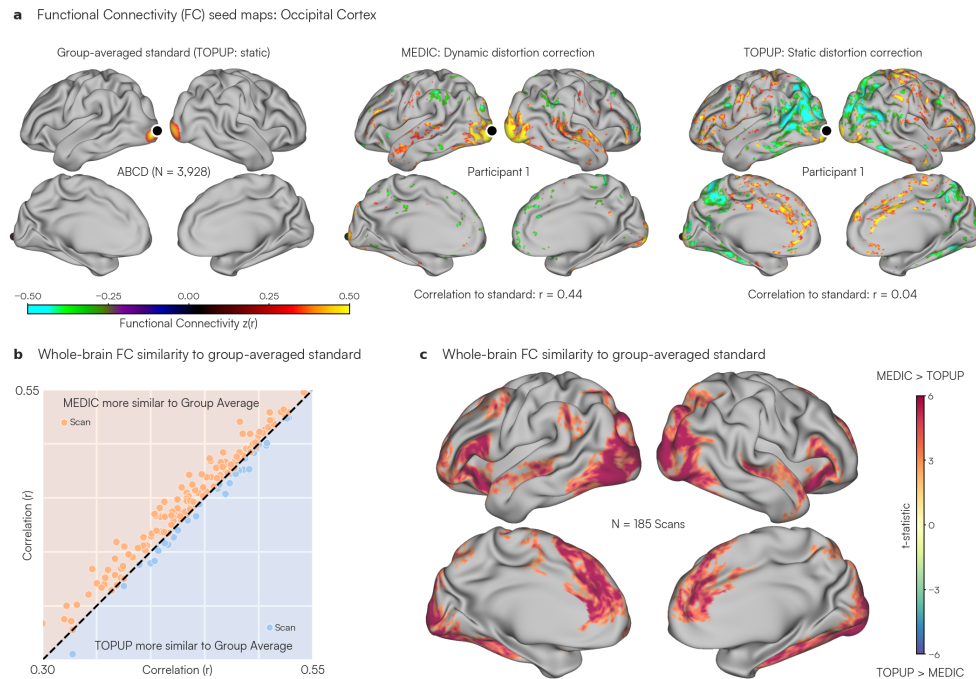

Fig. 3 Comparison of dynamic (MEDIC) and static (TOPUP) distortion correction against large-sample group-averaged data. (a) Resting-state functional connectivity maps from a single scan (~16 minutes) in the Adolescent dataset ($N = 185$). A seed placed in the occipital cortex (primary visual) is indicated by a black dot. Seed maps are displayed for data corrected using MEDIC (middle) and TOPUP (right) and compared to a functional connectivity map computed from the ABCD group ($N = 3,928$) average (left). Seed maps are thresholded to only display connectivity values above $|r| > 0.3$ for easier visualization. (b) Mean correlation of each scan from the Adolescent dataset to the ABCD group average. Each dot represents the mean similarity of a single scan (~10-16 min) of the Adolescent dataset to the ABCD group average. The y-axis represents the similarity to the ABCD group average using MEDIC correction while the x-axis represents the similarity for the TOPUP corrected version of the same data. The unity line represents the case where the MEDIC and TOPUP corrections achieved the same similarity to the group-averaged standard. Points that are orange and above the unity line indicate MEDIC corrected data that were on average more similar to the ABCD group average than TOPUP corrected data. Blue dots that are below the unity line indicate the opposite. (c) T-statistic map representing the spatial distribution of similarity to the ABCD group average. Each vertex on the surface represents a t-statistic value, estimated using a two-tailed paired t-test across all 185 scans of the Adolescent dataset between MEDIC and TOPUP correction. Warmer (red) colors indicated that MEDIC correction had higher similarity to the ABCD group average compared to TOPUP for that vertex, while cooler (blue) colors indicate the opposite.

Seeds maps from both MEDIC and TOPUP processed data were compared to the ABCD group-averaged data (Figure 3a; left). In the occipital cortex, the TOPUP corrected data showed correlations not observed in the ABCD group (Figure 3a, right: seed correlation to group-averaged data $r = 0.04$) that were removed by reprocessing the identical data with MEDIC (Figure 3a, middle: seed correlation to group-averaged data $r = 0.44$) (Squared Error: MEDIC = 0.03 (SD: 0.07), TOPUP = 0.07 (SD: 0.10); two-tailed paired $t = -84.6$; $p < 0.001$; $df = 59411$).

To quantify the benefits of dynamic distortion correction with MEDIC across the entire Adolescent dataset, cortical seed maps at every vertex for each scan were compared to the corresponding group-averaged standard map (ABCD) through spatial correlations. These spatial correlations were then averaged across all vertices (Figure 3b; y-axis). The same assessment was done with TOPUP (Figure 3b; x-axis). MEDIC corrected data were overall more similar to the ABCD group average compared to TOPUP corrected data (MEDIC: 147; TOPUP: 38; two-tailed paired $t = 9.37$; $p < 0.001$; $df = 184$).

Finally, we sought to understand the regions in which MEDIC improved distortion correction. We examined the spatial pattern of distortion correction differences by doing a vertex-wise paired t-test to generate a vertex-wise t-statistic whole-brain map showing those regions where MEDIC was more similar to the group-averaged data (Figure 3c; hot colors). A clustering based multiple comparisons correction was applied to correct to a significance level of 0.05 (uncorrected p-value 0.01) and leaving only statistically significant clusters. This whole-brain map of similarity to the group average revealed that the benefits of using MEDIC dynamic distortion correction were greatest in the medial prefrontal and occipital cortex (Figure 3c).

212 **2.4 MEDIC frame-wise distortion correction produces** 213 **superior anatomical alignment**

214 One goal of distortion correction is to improve co-registration of the fMRI to the
215 anatomical data. Therefore, we assessed alignment accuracy by using the gray and
216 white matter surfaces generated from anatomical segmentations [18]. When distortion
217 correction is optimal, the gray and white matter surfaces obtained from anatomical
218 data should also delineate the gray and white matter voxels in functional data on
219 both the cortical and cerebellar surfaces. For this assessment, data from three separate
220 SIEMENS Prisma MRI scanners at three different institutions: Washington University
221 in St. Louis (WashU, selected participant from the Adolescent dataset), University
222 of Minnesota (UMinn), and University of Pennsylvania (Penn) were processed and
223 distortion corrected using MEDIC and TOPUP. We used participants from three
224 different scanning sites to eliminate scanner-specific effects in the comparison between
225 MEDIC and TOPUP anatomical alignment. Gray and white matter surfaces produced
226 by anatomical segmentations from Freesurfer 7.3.2 [19] were overlaid on the averaged,
227 atlas-aligned, distortion corrected functional volumes.

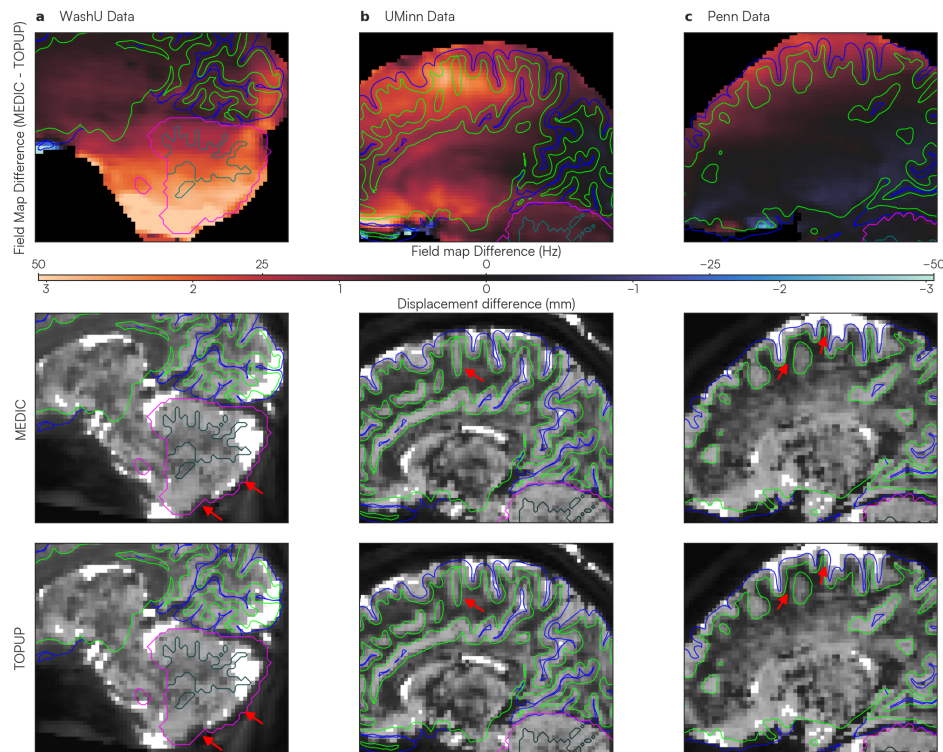

Fig. 4 Comparisons of anatomical surface alignment after dynamic (MEDIC) and static (TOPUP) distortion correction. Gray and white matter boundaries (blue and green outlines respectively for cortex; fuchsia and teal outlines respectively for cerebellum) were derived from freesurfer anatomical segmentations. Good alignment occurs when segmentation surfaces correctly delineate gray and white matter boundaries of the underlying functional data. Each column shows ME-fMRI data obtained from three different scanning sites: (a) WashU (selected participant from Adolescent dataset), (b) UMin and (c) Penn. The top row shows the difference in field maps between MEDIC and TOPUP (MEDIC - TOPUP). The colorbar denotes the magnitude of these differences, where warmer colors indicate TOPUP field maps had a lower B0 frequency and have a displacement that is more anterior compared to MEDIC for a particular voxel. The middle and bottom rows show anatomical surface overlays on the averaged, atlas-aligned ME-fMRI data. Red arrows indicate areas that MEDIC corrected data was more saliently aligned to the anatomical data compared to TOPUP corrected data.

Field map differences between MEDIC and TOPUP were found to occur along the slice-encoding direction for all participants (Figure 4). In regions with large MEDIC-TOPUP distortion differences (Figure 4; top row), we hypothesized that we would also exhibit observable differences in registration to anatomy. This appeared to be the case; and further, in all of these regions, the MEDIC image was better aligned to the anatomy than the TOPUP image.

In the WashU dataset (Figure 4a), the most prominent difference was observed in the cerebellum. In the TOPUP corrected data the inferior cerebellum was shifted approximately 3 mm anteriorly compared to the anatomical segmentation reference. MEDIC corrected data closely aligned with the cerebellar anatomy, suggesting a higher efficacy for cerebellar alignment. For the UMin dataset (Figure 4b), we identified discrepancies in the dorsal cerebral cortex. The sulci in the TOPUP corrected images were shifted 2-3 mm anteriorly relative to the anatomical reference. In contrast, the MEDIC corrected data showed a good agreement with the cortical anatomy. Finally, in the Penn dataset (Figure 4c), a distortion profile similar to that of the UMin data was observed. Specifically, the greatest differences appeared in the dorsal cortical region. The TOPUP corrected data displayed a 1-2 mm anterior shift in cortical structures relative to the anatomical reference. Meanwhile, the MEDIC corrected data maintained good alignment with the cortical anatomy.

2.5 MEDIC distortion correction is superior on local and global anatomical alignment metrics

To quantify anatomical alignment performance for MEDIC and TOPUP, we computed established local and global alignment metrics [18] between distortion corrected functional data and their corresponding T1w and T2w anatomical data (full statistical tables for each alignment metric are given in Supplemental Table 2). We computed

all alignment metrics for the Adolescent dataset across 185 scans from 21 participants
in both MEDIC and TOPUP corrected data.

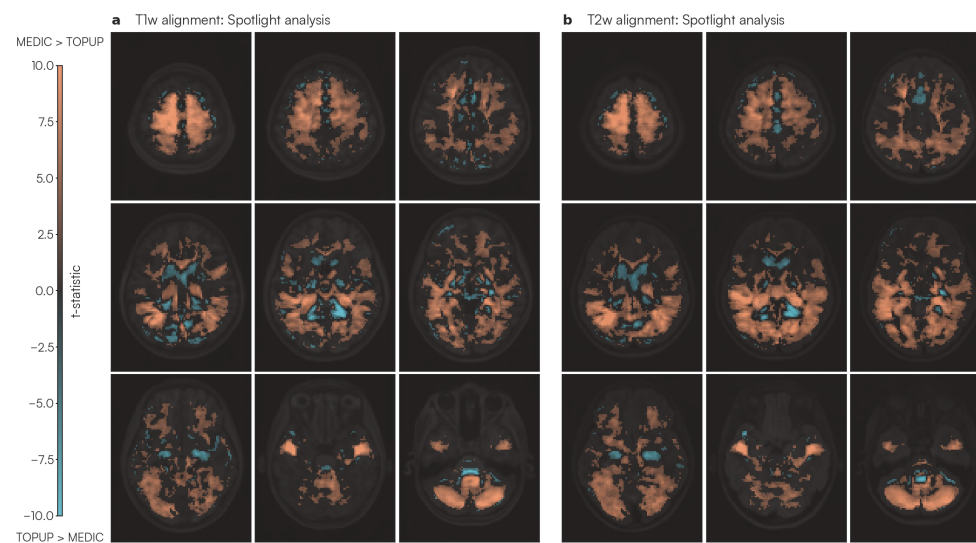

Fig. 5 Spotlight assessment of local similarity between distortion corrected functional and T1w/T2w anatomical data. T-statistic maps from local R^2 values were computed using a 3 voxel radius “spotlight” moving across the entire image. (a) shows the t-statistic between MEDIC and TOPUP for each R^2 spotlight between the functional image and the T1w anatomical image, while (b) shows the t-statistic between MEDIC and TOPUP for each R^2 spotlight between the functional image and the T2w anatomical image. Warmer colors indicate MEDIC corrected data had higher local similarity to anatomy compared to TOPUP corrected data.

To assess local image correspondence, we computed the squared correlation (R^2) within a “spotlight”, a 3 voxel radius sphere window, between each of T1w and T2w anatomical and the reference functional image. Two tailed paired t-tests were computed for each voxel across all functional data scans in the Adolescent dataset ($N = 185$) to determine which distortion correction strategy was more similar to the anatomy at a local spotlight. Clustering based multiple comparisons correction was applied to correct to a significance level of 0.05 (uncorrected p-value 0.01). Higher t-statistic values indicated MEDIC was more similar to the anatomical image than

263 TOPUP (Figure 5). MEDIC distortion corrected data had higher local similarity to
264 the anatomical data than TOPUP distortion corrected data in gray matter. Areas
265 where TOPUP performed better were restricted to areas of white matter and CSF,
266 particularly in white matter areas adjacent to the lateral ventricle.

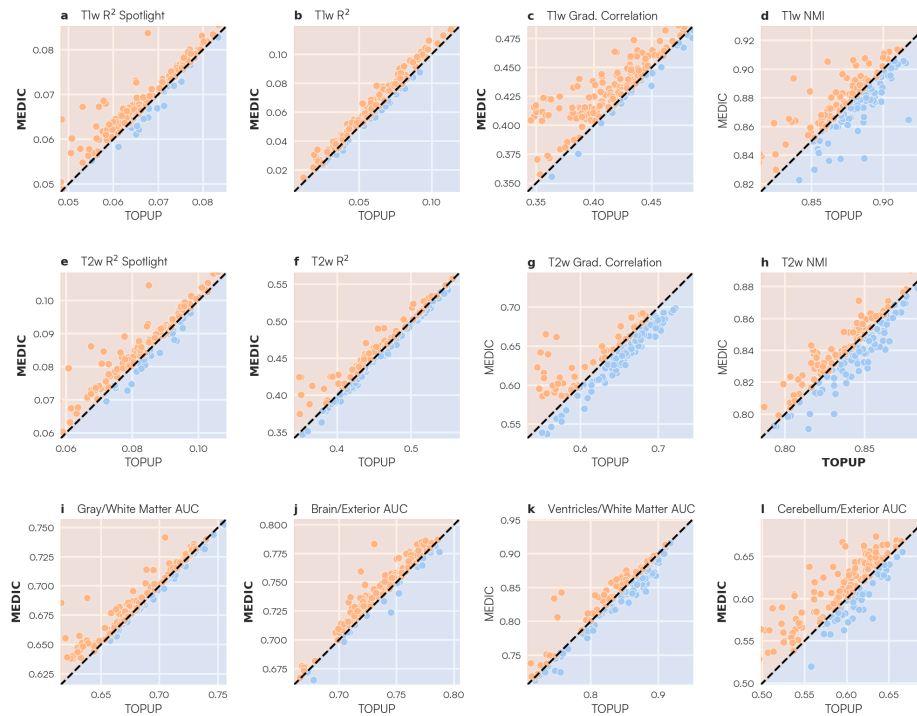

Fig. 6 Anatomical alignment metrics comparing MEDIC and TOPUP distortion correction methods. Distortion corrected functional images from each distortion correction method were compared against each T1w/T2w anatomical image for each alignment measure, where bar plots for each metric are displayed. Each bar plot represents the distribution of each anatomical alignment metric on each scan of the Adolescent dataset ($N = 185$). Orange bars indicate data corrected with MEDIC, while blue bars indicate data corrected with TOPUP. Bolded labels indicate that the alignment metric was statistically significant in favor of the method. (a,d) Spatial mean R^2 of local spotlight metric for both T1w and T2w images (see also Figure 5). Higher values indicate that a scan had, on average, higher local similarity to the anatomical images. Global alignment metrics such as (b,f) R^2 , (c,g) correlation of the gradient magnitude, and (d,h) normalized mutual information assess global correspondence of the distortion corrected functional data to T1w and T2w anatomical images [18]. Higher values indicate greater global image similarity to the anatomical image. (i,j,k,l) Segmentation metrics assessing accuracy of freesurfer based tissue segmentation on each functional image. Higher AUC values indicate that the anatomical segmentation was able to better discriminate between tissue types.

Further quantifying the local similarity, we computed the mean of R^2 values across all spotlights for each scan (Figure 6a). MEDIC significantly outperformed static TOPUP correction in both the T1w R^2 spotlight (MEDIC = 0.068 (SD: 0.007); TOPUP = 0.066 (SD: 0.008); two-tailed paired t = 7.133; p < 0.001; df = 184) and T2w R^2 spotlight (MEDIC = 0.083 (SD: 0.010); TOPUP = 0.081 (SD: 0.011); two-tailed paired t = 6.124; p < 0.001; df = 184) analyses.

To assess global image correspondence, we used multiple global metrics such as the squared correlation (R^2), correlation of the gradient magnitude, and normalized mutual information (NMI) between each distortion corrected functional image and each T1w and T2w anatomical image (Figure 6b) [18]. MEDIC significantly outperformed TOPUP on both T1w R^2 (MEDIC = 0.063 (SD: 0.028); TOPUP = 0.060 (SD: 0.028); two-tailed paired t = 11.284; p < 0.001; df = 184) and T2w R^2 (MEDIC = 0.457 (SD: 0.053); TOPUP = 0.454 (SD: 0.056); two-tailed paired t = 2.729; p = 0.007; df = 184) metrics, as well as the T1w gradient correlation (MEDIC = 0.43 (SD: 0.028); TOPUP = 0.414 (SD: 0.036); two-tailed paired t = 11.727; p < 0.001; df = 184) metric. TOPUP slightly outperformed MEDIC on the T2w NMI (MEDIC = 0.836 (SD: 0.026); TOPUP = 0.838 (SD: 0.026); two-tailed paired t = -1.985; p = 0.049; df = 184) metric.

Finally, we examined alignment along specific tissue boundaries, delineated by the participant's anatomical segmentation [18]. By overlaying the participant's anatomical segmentation on the time-average fMRI data, and computing the Receiver Operating Characteristic (ROC) curve, we determined how well each distortion correction method correctly delineated tissue types along specific boundaries by computing the area under the curve (AUC) value (Figure 6c). MEDIC significantly outperformed TOPUP correction in both the brain/exterior (MEDIC = 0.735 (SD: 0.035); TOPUP = 0.729 (SD: 0.034); two-tailed paired t = 11.488; p < 0.001; df = 184) the gray/white matter (MEDIC = 0.735 (SD: 0.035); TOPUP = 0.729 (SD: 0.034); two-tailed paired

$t=11.488$; $p < 0.001$; $df = 184$), and cerebellum/exterior (MEDIC = 0.607 (SD: 0.041); TOPUP = 0.596 (SD: 0.049); two-tailed paired $t=5.073$; $p < 0.001$; $df = 184$) boundaries.

3 Discussion

In fMRI studies, distortion of the source images is transmitted downstream, distorting all derived research findings and clinical maps [1]. Previously state-of-the-art methods employed static distortion correction techniques that depend on the acquisition of a separate field map image [5, 6]. However, static field mapping is limiting and becomes less accurate with larger head displacements during a scan [7, 9]. Given the massive challenge of head motion, especially in children, the elderly, and patient populations [10, 20–22], motion robust distortion correction is crucial for the success of fMRI studies in these subpopulations.

Despite the conceptual superiority of dynamic field mapping approaches, prior attempts have not been widely adopted by the neuroimaging community [23, 24]. This is largely due to the lack of availability of multi-echo sequences, difficulty in implementation, and widely available open-source releases of said approaches. With the recent growing interest and use of ME-fMRI for neuroimaging studies, our proposed method, MEDIC, provides researchers the capability to address dynamic B0 changes due to head motion. MEDIC is provided as a freely available open source tool, and will further motivate the use of ME-fMRI in neuroimaging studies.

3.1 ME-fMRI enhances sensitivity, reliability, and signal coverage in neuroimaging

ME-fMRI has many benefits over single-echo fMRI (SE-fMRI) and has been established for at least a decade [13, 14, 25]. ME-fMRI allows for multiple echoes to be analyzed separately or as an optimally combined time series, which exhibits higher

319 SNR and improves statistical power of analyses in regions of high susceptibility. Mul-
 320 tiple echoes also allow for additional denoising capabilities through ME-ICA [13, 26]
 321 or denoising pipelines, such as tedana [27].

322 Recent neuroimaging breakthroughs, such as the discovery of the somato-cognitive
 323 action network (SCAN), in the central sulcus, which was previously thought to be
 324 the exclusive domain of effector-specific primary motor cortex [16], utilized ME-fMRI
 325 data. ME-fMRI was also used to discover that the ventromedial prefrontal cortex
 326 (vmPFC), a region plagued by massive distortions, includes an enlarged salience
 327 network node in depression patients [28]. Similarly, ME-fMRI was able to identify
 328 individual-specific persistent brain changes after a single dose of the psychedelic
 329 psilocybin [29].

330 Patient- (clinical) and individual-specific (research) precision functional mapping
 331 (PFM) [30] are specific applications of RSFC and task fMRI where ME-fMRI and by
 332 extension MEDIC are most valuable. Averaging fMRI data across individuals blurs
 333 spatial boundaries, effectively smoothing the underlying data [16, 30–37]. Therefore,
 334 group-averaging partially obscures the greater spatial precision obtainable with ME-
 335 fMRI and MEDIC. Hence, it may not be a coincidence that several strong proponents
 336 of ME-fMRI have been using it for PFM, through which greater confidence in spatial
 337 details can be directly converted into neuroscientific insights [15, 16, 28, 29, 38]. If
 338 the goal is individual-specific PFM, then ME-fMRI and MEDIC improve SNR and
 339 distortion correction, with the minor cost of slightly longer data processing times
 340 and increase in TR. Furthermore, with MEDIC, field map scans can be eliminated
 341 from the scanning protocol, eliminating the risk that some field maps end up motion
 corrupted or lost altogether.

342

3.2 MEDIC further boosts the capabilities of ME-fMRI

through dynamic field map correction

Head motion also impacts distortions by changing the spatial distribution of the B0 field inhomogeneity [7, 9]. Changes to the B0 magnetic field result when someone rotates their head out of the slice plane (i.e. readout and phase encoding directions). Traditional static field maps cannot account for these time-varying changes to the field, since they only measure the B0 field at a single time point before or after a scan. In addition, any head motion that occurs between the field map acquisition and the fMRI scan will also reduce the accuracy of distortion correction due to localization errors.

Computing the phase evolution across multiple echo times across a ME-fMRI sequence allows one to compute a field map for each data frame, allowing for the tracking of magnetic field (B0) inhomogeneities dynamically and as close to real-time as possible. With MEDIC, this results in two main benefits. First, this allows MEDIC to measure the B0 field at each TR, allowing for the measurement of any time-varying changes to the field. Second, since MEDIC field maps are inherently co-registered to the ME-fMRI data it is correcting, and eliminating any errors in co-registration that may arise from separate field map acquisitions.

As a general observation, for every 1 degree of head rotation outside of the slice plane, we estimated a maximum change in the B0 field of 5 Hz/0.3 mm in our data, representing the maximum error in distortion correction one would obtain by using a static field map. Therefore, any functional connectivity analysis done in the presence of notable head motion would benefit from MEDIC dynamic distortion corrections. In living participants, motion can never be fully eliminated, even when using external devices such as head restraints to mitigate head motion [39] or sedation, which often is prohibitive in studies. Infants, children, the elderly and patient populations typically

369 have the highest head motion [10, 20–22] and utilization of ME-fMRI and MEDIC
370 will likely be most beneficial in these groups.

371 **3.3 MEDIC provides superior distortion correction due to** 372 **self-reference**

373 MEDIC field maps generated correction results more similar to group-averaged data
374 than those produced by the TOPUP method. Importantly, this occurred even though
375 the group-averaged data had been distortion-corrected using TOPUP- a circumstance
376 that one would assume would inherently be biased towards TOPUP’s performance.
377 Notably, we observed greater correspondence between MEDIC and the group-averaged
378 functional connectivity maps within the medial prefrontal cortex and the occipital
379 regions. In addition, there were still large local distortions even after correction with
380 TOPUP, particularly in the dorsal cortical surface and cerebellum.

381 We attribute MEDIC’s superior distortion correction capabilities to the fact that
382 MEDIC uses field maps sourced from the same data it is correcting. This “self-
383 reference” property provides two main benefits: first, fluctuations in head motion may
384 have led to differences in the measured field, which static field maps only measure at
385 a single point in time, potentially causing inaccurate localization of B0 field inhomogeneities and, consequently, less than ideal distortion correction. Second, a single time
386 point static field map might not accurately estimate the B0 field inhomogeneity of
387 the scan it is meant to correct, leading to suboptimal distortion correction. This can
388 result from a mismatch in acquisition parameters from the fMRI data and the field
389 map data, leading to differences in affected B0 inhomogeneity. In such cases, MEDIC
390 based distortion correction is able to correct for additional off-resonance effects.

391

3.4 On parameter selection in ME-fMRI and MEDIC

Despite the benefits of ME-fMRI, one drawback is the requisite increase in TR due to the collection of additional echoes [25]. For single-echo fMRI acquisitions, echo times are typically around ~30 ms (TE). In multi-echo, any additional echo after this time represents the increase in TR over a single-echo acquisition. For example, for a 3-echo acquisition with echo times of 15 ms, 30 ms, and 45 ms, would require an extra 15 ms per RF pulse compared to a single echo acquisition. This increase in TR can be mitigated if one were to reduce the number of slices, at the cost of a smaller field of view (FOV), or by increasing the parallel imaging acceleration factors, while maintaining the same FOV. Acceleration techniques, including both in-plane undersampling and multi-band (simultaneous multi-slice), are a must if one desires multiple echoes, a TR of ~1 second and resolutions of 2.4 mm or smaller. Most recent ME fMRI sequences seem to utilize 3-5 echoes with the second echo around ~30 ms [15, 40–43]. The acquisition of higher spatial resolution images is additionally challenging with ME fMRI as even more acceleration is required in order to acquire multiple echoes without unacceptably long readout times and/or TRs.

The addition of MEDIC does not largely change these considerations. In our study, relatively late echo times were used ($TE_1 = 14.2$ ms, $TE_2 = 38.93$ ms), but still found to be effective at measuring phase and correcting distortion. The use of earlier echo times may improve the performance of MEDIC even further, particularly in areas of high susceptibility [44]. MEDIC only requires the use of two echoes to compute a field map, which is under the typical acquisition of 3-5 echoes. However, in cases where users may want to use larger echo spacings, the identifiability of the field map computation may breakdown, preventing accurate field map estimations. In such cases, more echoes may be preferred to obtain a unique solution.

417 **3.5 MEDIC is computationally efficient and open-source**

418 Our open-source implementation of MEDIC is optimized, resulting in computational
419 times comparable to TOPUP for an entire dataset. Overall, the computational time
420 to estimate MEDIC field maps over an entire dataset is generally comparable to the
421 processing time required by TOPUP in its field map estimation process. Computation
422 can be further reduced by running MEDIC’s parallel algorithm on a computer with
423 multiple cores.

424 While previous methods of multi-echo dynamic distortion correction have
425 been suggested [23, 24], lack of functioning open source implementations of
426 such methods have impeded their adoption. We therefore release our imple-
427 mentation of MEDIC as an open-source package, which can be found at
428 <https://github.com/vanandrew/warppkit>. This package is a Python library that can
429 be integrated in a variety of processing pipelines and existing neuroimaging tools with
430 output formats into AFNI, FSL, and ANTs [45–47]. We hope that this will facilitate
431 the adoption of MEDIC in the neuroimaging community.

432 **3.6 Multi-echo framewise distortion correction for motion** 433 **robust fMRI**

434 MEDIC’s dynamic, frame-wise distortion correction, is not only conceptually supe-
435 rior to static field-map approaches, but significantly improves the accuracy of fMRI
436 maps, especially in the presence of head motion. MEDIC is easy-to-implement and
437 use and despite computing a dynamic field map at each data frame, is no slower than
438 previously standard static distortion correction (i.e., TOPUP). ME-fMRI is recently
439 gaining popularity more rapidly, at least in part due to its benefits for patient- or
440 individual-specific precision functional mapping (PFM) [30]. MEDIC’s dynamic dis-
441 tortion correction capability provides another driving reason to acquire multi-echo
data. For fMRI applications aiming to maximize spatial precision, such as PFM, or

442

intervention and neuromodulation targeting with fMRI, MEDIC provides yet another 443
444 powerful reason to switch from single- to multi-echo.

4 Methods

4.1 Multi-Echo DIstortion Correction (MEDIC)

To obtain field maps at each frame of a ME-fMRI acquisition, phase at multiple echo times must be measured. The field map is the slope of the relationship between phase and echo time. Therefore, at a minimum, at least two echoes are needed to compute the phase accumulation over time, i.e. the field map.

Computing the field map is complicated by several factors. First, the phase measured at each echo time contains a constant offset, such that the phase at zero echo time is not zero. This is a result of the coil combination process during reconstruction of the phase images, which can result in a phase offset [48]. The second is the wrapping of the phase measurements, which bounds the domain of the measured phase between $[-\pi, \pi]$ [49]. This is a result of the phase being a periodic function and is a common problem when measuring a signal's phase information. Finally, the measured field map obtained from an ME-fMRI image is in the space of the distorted image, and must be transformed to the undistorted space to be used for distortion correction.

4.1.1 The wrapped phase difference problem

Consider a single frame of ME-fMRI data, where n echoes of phase and magnitude data are acquired at different echo times $t_1, t_2, \dots, t_n$. Using the phase difference method [5, 49], the phase information of the ME-EPI data can be related to the B0 field inhomogeneity by the following:

$$\Delta\phi = \gamma\Delta B_0\Delta t \quad (1)$$

where $\Delta\phi$ is the phase difference between two echoes, γ is the gyromagnetic ratio, ΔB_0 is the B0 field inhomogeneity, and t is the echo time difference. For brevity, we

denote the field map as f , which is defined as $f = \gamma \Delta B_0$. When images acquired from
more than two echoes are available, Equation 1 generalizes to:

$$\begin{bmatrix} \phi_1(\vec{r}) \\ \phi_2(\vec{r}) \\ \vdots \\ \phi_n(\vec{r}) \end{bmatrix} = f(\vec{r}) \begin{bmatrix} t_1 \\ t_2 \\ \vdots \\ t_n \end{bmatrix} \quad (2)$$

where $\vec{r}$ is the spatial location for a given voxel, and n denotes the number of
echoes in the data. Solving Equation 2 for f amounts to solving N linear systems,
where N is the number of voxels in the image.

In practice, solving Equation 2 is complicated by two additional effects. The first is
that phase information acquired from the scanner is wrapped, such that phase values
beyond the range of $[-\pi, \pi]$, are wrapped back into the other side of the interval.
Second, Equation 2 assumes that the phase accumulation at $t=0$ is zero, a fact which,
depending on the specifics of the coil-combine algorithm applied to the phase data, is
often not the case. The full model accounting for both of these effects is given by:

$$\begin{bmatrix} (\Omega(\phi_1(\vec{r})))^u \\ (\Omega(\phi_2(\vec{r})))^u \\ \vdots \\ (\Omega(\phi_n(\vec{r})))^u \end{bmatrix} = f(\vec{r}) \begin{bmatrix} t_1 \\ t_2 \\ \vdots \\ t_n \end{bmatrix} + \phi_0(\vec{r}) \quad (3)$$

where Ω is a wrapping operator that, such that $\phi_n^{wrapped} = \Omega(\phi_n)$, the wrapped
phase, and $(\cdot)^u$ is an unwrapping operator, such that $\phi_n = (\Omega(\phi_n))^u = \phi_n^{wrapped} +$
 $2\pi k$ for some integer k , and ϕ_0 is the phase accumulation at $t = 0$. Note that the
wrapped phase $\phi_n^{wrapped}$ is what is measured off the scanner. With the addition of
phase wrapping and offset effects, Equation 3 is no longer a simple linear system when
trying to solve for f .

484 4.1.2 Phase offset correction and unwrapping

485 Estimation and removal of the phase offset is accomplished using the MCPC-3D-S
486 algorithm [48]. MCPC-3D-S estimates the phase offset by computing the unwrapped
487 phase difference between the first and second echoes of the data, then estimating
488 the phase offset by assuming linear phase accumulation between the first and second
489 echoes. This is given by the following:

$$\phi_0(\vec{r}) = \Omega(\phi_1(\vec{r})) - \left(\frac{t_1}{t_2 - t_1} \right) (\Omega(\phi_2(\vec{r})) - \Omega(\phi_1(\vec{r})))^u \mod 2\pi \quad (4)$$

490 In the case of MCPC-3D-S, the ROMEO unwrapping algorithm is used to unwrap
491 $(\Omega(\phi_2(\vec{r})) - \Omega(\phi_1(\vec{r})))$ [49]. Once ϕ_0 is computed, the effects of the phase offset can
492 be removed from Equation 3 by subtracting ϕ_0 from the phase at each echo time.

493 Phase unwrapping is performed using the ROMEO algorithm [49]. Phase informa-
494 tion at later echoes tend to suffer from phase wrapping more than phase information
495 at earlier echoes due to larger amounts of phase accumulation. This can degrade the
496 performance of phase unwrapping algorithms that only consider the phase unwrapping
497 problem at each echo time independently. ROMEO is able to constrain the unwrapping
498 solution across all echoes by modeling the linear phase accumulation across echoes.
499 This provides more accurate phase unwrapping solutions over other phase unwrapping
500 methods, but requires the removal of phase offsets prior to unwrapping.

501 4.1.3 Temporal phase correction

502 Once the phases of all frames in a single ME-fMRI scan are unwrapped. A temporal
503 correction step is applied to ensure phase unwrapping consistency across frames. For
504 each frame, the phase of the first echo is considered against every other frame in
505 an ME-fMRI scan that has a similar correlation with their corresponding magnitude
image. Within a group of frames with a correlational similarity of 0.98 or greater,

506

the phase values are corrected by adding/subtracting the nearest 2π multiple that
minimizes the difference to the mean phase value of the group, given by:

$$\phi_{m,1}^{offset}(\vec{r}) = 2\pi \cdot \left\lfloor \frac{\overline{\phi_{m,1}}(\vec{r}) - \phi_{m,1}}{2\pi} \right\rfloor \quad (5)$$

where m denotes the frame index of the EPI time series, $\lfloor \cdot \rfloor$ denotes the rounding
operator, and $\overline{\phi_{m,1}}(\vec{r})$ is the mean phase value for the grouped first echo frames similar
to frame m . Temporal phase correction for subsequent echos is performed by linearly
projecting the expected phase values beyond the previous echos:

$$\phi_{m,n}^{offset}(\vec{r}) = 2\pi \cdot \left\lfloor \frac{1}{2\pi} \cdot \left(\phi_{m,n}(\vec{r}) - t_n \cdot \sum_{i=1}^{n-1} \frac{\phi_{m,i}(\vec{r})t_i}{\sum_{j=1}^{n-1} t_j^2} \right) \right\rfloor \quad (6)$$

where n denotes the index of any echo after the first echo, and t is the echo time
for the associated echo.

4.1.4 Weighted field map computation

Field map estimation is accomplished with a weighted linear regression model. Since
signal decay increases with echo time, SNR at later echoes tends to be lower than
at earlier echoes, especially in areas of high susceptibility. To reduce the influence of
voxels with low signal on the field map estimation, we weight by the squared magnitude
of the signal at each echo time. Solving for Equation 2 then becomes a weighted least
squares problem:

$$W\phi(\vec{r}) = Wf(\vec{r})\mathbf{t} \quad (7)$$

where W is a diagonal weight matrix containing the magnitude of the signal at
each echo time, $\phi(\vec{r})$ is the vector of phase values at each echo time for each voxel,
and $\mathbf{t}$ is the vector of echo times. Equation 7 is computed for each frame to yield a
field map time series corresponding to each frame of the ME-fMRI time series.

526 4.1.5 Low rank approximation

527 To reduce the effects of temporal noise components in the field maps, we employ a
 528 low rank approximation approach. This step is vital for removing large field changes
 529 along the borders of the brain, which tend to contain spurious changes in the field
 530 map due to a lack of signal or high measurement noise. The low rank approximation
 531 problem can be formulated as follows:

$$\min_{\hat{f}} \|f - \hat{f}\|_2 \quad \text{subject to } \text{rank}(\hat{f}) \leq n \quad (8)$$

532 where f is the field map time series, reshaped as an $N \times T$ matrix (where N is the
 533 voxel dimension and T is the time dimension), $\hat{f}$ is the low rank approximation of f ,
 534 and n is the rank of the approximation. The solution to Equation 8 is given by the
 535 Eckart–Young–Mirsky theorem [50], which is simply the n -truncated singular value
 536 decomposition of f :

$$\hat{f} = U \Sigma_n V^T \quad (9)$$

537 where U and V are the left and right singular vectors of f , respectively, and Σ_n
 538 is the diagonal matrix of the first n singular values of f . For the solution estimated
 539 from Equation 9 in our results, we used $n = 10$.

540 4.1.6 Displacement Field Inversion

541 Finally, to obtain the final field map in the undistorted space, each frame of the field
 542 map time series is converted to a displacement field using the readout time and voxel
 543 size of the data. This displacement field is then inverted to the nearest diffeomorphic
 544 inverse to obtain the final field map in the undistorted space. Displacement field
 545 inversion was performed using the *InvertDisplacementFieldImageFilter* of the ITK
 library [51].

546

4.2 Data Acquisition

4.2.1 Head motion dataset

Head motion data was collected on a single adult participant to assess MEDIC's capability in measuring and correcting B0 field changes due to head movement. Participant was asked to rotate their head along each cardinal axis of the scanner, while 3 TOPUP spin-echo field maps (TR: 8 s, TE: 66 ms, 72 Slices, FOV: 110x110, Voxel Size: 2.0mm) pairs and magnitude/phase ME-fMRI data (TR: 1.761 s, TEs: 14.2, 38.93, 63.66, 88.39, 113.12 ms, 72 Slices, FOV: 110x110, Voxel Size: 2.0 mm, Multi-Band: 6, iPAT: 2) were collected using a 3T whole-body scanner (Prisma, Siemens Healthcare). For each rotated head position, ~3 minutes of ME-fMRI data was collected. To serve as a reference for highly precise resting-state functional connectivity data, ~150 minutes of additional ME-fMRI data was collected over 4 scanning sessions. For anatomical images, T1w (Multi-echo MPRAGE, TR: 2.5 s, TEs: 1.81, 3.6, 5.39, 7.18 ms, 208 Slices, FOV: 300x300, Voxel Size: 0.8 mm, Bandwidth: 745 Hz/px) and T2w (T2 SPACE, TR: 3.2, TE: 565 ms, 176 Slices, Turbo Factor: 190, FOV: 256x256, Voxel Size: 1 mm, Bandwidth: 240 Hz/px) were collected.

4.2.2 Adolescent dataset

A dataset with 21 participants was acquired to assess MEDIC's distortion correction performance on a group level (ages: 9-12; 8M, 13F; 15 Control, 1 ASD, 6 ADHD). TOPUP spin-echo field maps (TR: 8 s, TE: 66 ms, 72 Slices, FOV: 110x110, Voxel Size: 2.0mm) and magnitude/phase ME-fMRI data (TR: 1.761 s, TEs: 14.2, 38.93, 63.66, 88.39, 113.12 ms, 72 Slices, FOV: 110x110, Voxel Size: 2.0 mm, Multi-Band: 6, iPAT: 2) was collected using a 3T whole-body scanner (Prisma, Siemens Healthcare). For each participant, three scans of ME-fMRI data were collected (2x ~16 minutes, 1x ~10 minutes) across 2-5 sessions. For anatomical images, T1w (MPRAGE, TR: 2.5 s, TEs: 2.9 ms, 176 Slices, FOV: 256x256, Voxel Size: 1.0 mm, Bandwidth: 240 Hz/px)

and T2w (T2 SPACE, TR: 3.2, TE: 565 ms, 176 Slices, Turbo Factor: 200, FOV: 256x256, Voxel Size: 1 mm, Bandwidth: 4882 Hz/px) images were also collected. Real time motion monitoring was used during all acquisitions [52].

4.2.3 UMin dataset

A single adult participant (age: 25) with TOPUP spin-echo field maps (TR: 8 s, TE: 66 ms, 72 Slices, FOV: 110x110, Voxel Size: 2.0mm) and magnitude/phase ME-fMRI data (TR: 1.761 s, TEs: 14.2, 38.93, 63.66, 88.39, 113.12 ms, 72 Slices, FOV: 110x110, Voxel Size: 2.0 mm, Multi-Band: 6, iPAT: 2) was collected using a 3T whole-body scanner (Prisma, Siemens Healthcare). ME-fMRI data was collected over 4 sessions, with a total of ~174 minutes of resting-state data acquired. For anatomical images, T1w (MPRAGE, TR: 2.5 s, TEs: 2.9 ms, 176 Slices, FOV: 256x256, Voxel Size: 1.0 mm, Bandwidth: 240 Hz/px) and T2w (T2 SPACE, TR: 3.2, TE: 565 ms, 176 Slices, Turbo Factor: 190, FOV: 256x256, Voxel Size: 1 mm, Bandwidth: 240 Hz/px) were collected.

4.2.4 Penn dataset

A single adult participant (age: 30) with TOPUP spin-echo field maps (TR: 8 s, TE: 66 ms, 72 Slices, FOV: 110x110, Voxel Size: 2.0mm) and magnitude/phase ME-fMRI data (TR: 1.761 s, TEs: 14.2, 38.93, 63.66, 88.39, 113.12 ms, 72 Slices, FOV: 110x110, Voxel Size: 2.0 mm, Multi-Band: 6, iPAT: 2) was collected using a 3T whole-body scanner (Prisma, Siemens Healthcare). Two ~6 minute scans of resting-stage ME-fMRI data was collected. For anatomical images only a T1w (MPRAGE, TR: 2.5 s, TEs: 2.9 ms, 176 Slices, FOV: 256x256, Voxel Size: 1.0 mm, Bandwidth: 240 Hz/px) image was collected.

595

4.2.5 ABCD dataset

A large-scale group averaged resting-state functional connectivity map from the Adolescent Brain Cognitive Development (ABCD) study was used to compare individual functional connectivity to averaged group data. This group average map used strict denoising ($N = 3,928$; >8 min; RSFC data post frame censoring at a filtered frame-wise displacement <0.08 mm) to remove the effects of nuisance variables such as head motion and respiration [17]. During ABCD data preprocessing, FSL TOPUP was used for distortion correction. More information on ABCD dataset processing can be found in [53].

4.3 Processing pipeline

We compared MEDIC's dynamic distortion correction to the gold-standard of static distortion correction, FSL TOPUP [6]. For all comparisons, a common pipeline was used where all processing steps were kept the same, with the exception of the distortion correction method. For the MEDIC pipeline, field maps were computed and corrected for each frame of the ME-fMRI data using MEDIC. For the TOPUP pipeline, field maps were processed using FSL TOPUP [6], then coregistered to the ME-fMRI data using 4dfp tools [54]. The same field map was then applied to each frame of the ME-fMRI for distortion correction. Note that for the low motion dataset, only TOPUP correction was used as a distortion correction method during preprocessing.

Both T1w and T2w anatomical data were processed by debiasing using FSL FAST [46] before passing into Freesurfer for anatomical segmentation [19]. Anatomical data was then aligned to the MNI152 atlas [55, 56] using 4dfp tools [54]. For ME-fMRI data, slice time correction and motion correction using 4dfp tools. Bias field correction of the ME-fMRI data was performed using N4 Bias field correction [47]. Coregistration of the functional data to the anatomical data via the T2w image was performed using 4dfp tools [54]. The final atlas aligned functional data was computed using a one

step resampling of the concatenated transforms (motion correction, distortion correction, functional to anatomical coregistration, anatomical to atlas coregistration) using FSL applywarp [46]. The ME-fMRI data was combined into an optimally weighted combined image prior to nuisance regression and mapping to the surface using Connectome Workbench [57]. Frame censoring was applied to remove the effects of head motion using a FD threshold of 0.08 after filtering for respiration [58].

4.4 Code Availability

The implementation for MEDIC can be found at <https://github.com/vanandrew/warppkit>. Code for the processing pipeline can be found at https://github.com/DosenbachGreene/processing_pipeline. Code for data analysis and figure generation can be found at https://github.com/vanandrew/medic_analysis.

5 Acknowledgements

This work was supported by NIH grants NS123345 (B.P.K.), NS098482 (B.P.K.), MH121518 (S.M.), MH129616 (T.O.L.), T32DA007261 (S.R.K.), DA041148 (D.A.F.), DA041112 (D.A.F.), MH115357 (D.A.F.), MH096773 (D.A.F. and N.U.F.D.), MH122066 (E.M.G., D.A.F. and N.U.F.D.), MH121276 (E.M.G., D.A.F. and N.U.F.D.), MH124567 (E.M.G., D.A.F. and N.U.F.D.), NS129521 (E.M.G., D.A.F. and N.U.F.D.), and NS088590 (N.U.F.D.); by the National Spasmodic Dysphonia Association (E.M.G.); by the Taylor Family Foundation (T.O.L.); by the Intellectual and Developmental Disabilities Research Center (N.U.F.D.); by the Kiwanis Foundation (N.U.F.D.); by the Washington University Hope Center for Neurological Disorders (E.M.G., B.P.K. and N.U.F.D.); and by Mallinckrodt Institute of Radiology pilot funding (E.M.G. and N.U.F.D.). Computations were performed using the

facilities of the Washington University Research Computing and Informatics Facility, which were partially funded by NIH grants S10OD025200, 1S10RR022984-01A1 and 1S10OD018091-01. Additional support is provided by the McDonnell Center for Systems Neuroscience.

6 Competing Interests

A.N.V., D.A.F. and N.U.F.D. have a financial interest in Turing Medical Inc. and may benefit financially if the company is successful in marketing FIRMM motion monitoring software products. A.N.V., D.A.F. and N.U.F.D. may receive royalty income based on FIRMM technology developed at Washington University School of Medicine and Oregon Health and Sciences University and licensed to Turing Medical Inc. D.A.F. and N.U.F.D. are co-founders of Turing Medical Inc. These potential conflicts of interest have been reviewed and are managed by Washington University School of Medicine, Oregon Health and Sciences University and the University of Minnesota. A.N.V. is now an employee of Turing Medical Inc. The other authors declare no competing interests.

7 Supplemental Material

7.1 Rigid-body alignment parameters for head motion data.

Supplementary Table 1 Average (Std. Dev.) of alignment parameters for each head position

Task	rx (deg)	ry (deg)	rz (deg)	tx (mm)	ty (mm)	tz (mm)
Neutral	-0.09 (0.04)	-0.15 (0.08)	-0.08 (0.09)	-0.17 (0.13)	-0.06 (0.04)	0.02 (0.07)
Rotate +z	-1.54 (0.10)	-1.47 (0.05)	14.96 (0.08)	-2.26 (0.23)	-0.69 (0.04)	-2.94 (0.31)
Rotate -z	0.99 (0.07)	-1.90 (0.08)	-9.78 (0.05)	-3.84 (0.05)	-0.26 (0.04)	-1.52 (0.09)
Rotate +x	10.64 (0.27)	-2.510 (0.15)	0.85 (0.07)	-0.98 (0.10)	4.93 (0.18)	3.78 (0.17)
Rotate -x	-13.73 (0.24)	-2.799 (0.07)	-0.94 (0.16)	-2.45 (0.25)	-4.22 (0.07)	0.71 (0.14)
Rotate +y	-1.38 (0.05)	-10.79 (0.06)	21.44 (0.06)	2.72 (0.08)	-2.15 (0.04)	-5.35 (0.15)
Rotate -y	0.09 (0.09)	8.58 (0.22)	-18.85 (0.12)	-5.79 (0.13)	-1.21 (0.04)	-3.31 (0.07)

7.2 Anatomical alignment metrics comparing MEDIC and TOPUP distortion correction methods.

664

663

Supplementary Table 2 Alignment metrics MEDIC vs. TOPUP

Metric	MEDIC	TOPUP	t-statistic	p-value	df
T1w R ² Spotlight	0.068 (0.007)	0.066 (0.008)	7.133	<0.001	184
T2w R ² Spotlight	0.083 (0.010)	0.081 (0.011)	6.124	<0.001	184
T1w R ²	0.063 (0.028)	0.060 (0.028)	11.284	<0.001	184
T2w R ²	0.457 (0.053)	0.454 (0.056)	2.729	0.007	184
T1w Grad. Correlation	0.43 (0.028)	0.414 (0.036)	11.727	<0.001	184
T2w Grad. Correlation	0.637 (0.04)	0.638 (0.054)	-0.371	0.711	184
T1w NMI	0.872 (0.029)	0.872 (0.029)	-0.106	0.915	184
T2w NMI	0.836 (0.026)	0.838 (0.026)	-1.985	0.049	184
Gray/White Matter AUC	0.692 (0.031)	0.686 (0.036)	6.598	<0.001	184
Brain/Exterior AUC	0.735 (0.035)	0.729 (0.034)	11.488	<0.001	184
Ventricles/White Matter AUC	0.829 (0.057)	0.829 (0.062)	-0.058	0.954	184
Cerebellum/ Exterior AUC	0.607 (0.041)	0.596 (0.049)	5.073	<0.001	184

7.3 TOPUP field map for high motion data

665



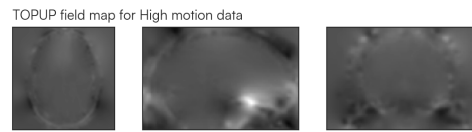

Supplemental Figure 1 TOPUP field map for high motion data. Spin-echo field maps (TR: 8 s, TE: 66 ms, 72 Slices, FOV: 110x110, Voxel Size: 2.0mm) were collected prior to high motion data collection to simulate a typical acquisition of a field map. Field map data was acquired when the head was in the neutral position. Scans were subsequently passed into TOPUP for B0 field estimation using TOPUP's default settings. The same field map was applied to all frames for correction, regardless of head position, after motion correction to a reference frame.

7.4 MEDIC field maps can measure respiration induced B0 field changes

One well known phenomenon is the effect of respiration on the B0 field [59]. As the participant inhales and exhales, the shifting of organs within the thoracic and abdominal regions, coupled with alterations in the oxygenation levels of the breathed-in gas, leads to global oscillations in the B0 field. These global oscillations, through dynamic field mapping, can be measured by MEDIC field maps. We aimed to examine whether respiration could be measured solely with a MEDIC dynamic field map, through averaging of all voxels in the field map and high pass filtering the resultant signal (4th order butterworth, 0.15 Hz cutoff frequency) to obtain an estimation of the participant's respiration signal.



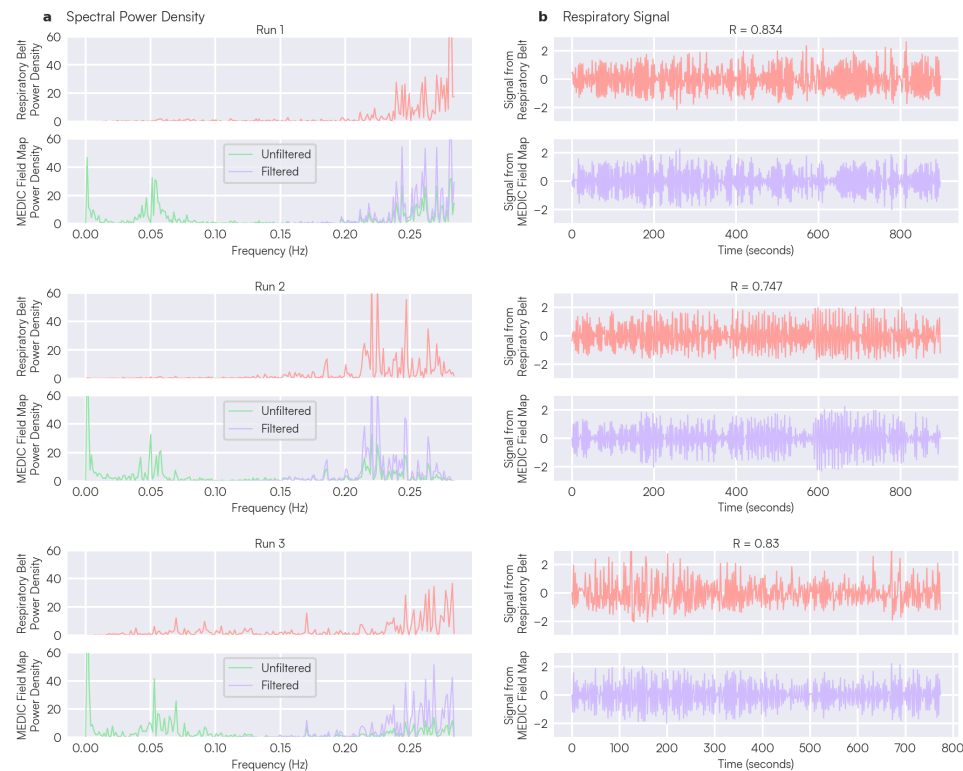

Supplemental Figure 2 Comparison of respiration signal from respiratory belt against respiration signal extracted from MEDIC field maps across 3 runs of the same participant. All data was mean/std. dev. normalized before each analysis. (a) Power spectral density of signal from respiratory belt and MEDIC field maps. Red spectral plot indicates spectral frequency content collected from respiratory belt data from each run. Green and purple spectral plots indicate the frequency content from the average field map time series before and after filtering with a high pass filter for each run (butterworth filter; 4th order; cutoff frequency 0.15 Hz). (b) Signal from the respiratory belt (red) and filtered signal (purple) from the MEDIC field across each run. R values above each plot run indicates the correlation between the two signals.

MEDIC field maps were computed for a single participant with three runs of ME-EPI data with corresponding respiration belt data for comparison Supplemental Fig. 2. MEDIC field maps contain spectral frequency content in the 0.2 Hz to 0.3 Hz band, which generally corresponds to frequencies associated with respiration (~12 - 20 breaths per minute). Filtering the MEDIC field map signal with a high pass filter (4th

681

order butterworth, 0.15 Hz cutoff frequency) isolates these frequencies for comparison
to the respiration signal acquired from the respiratory belt. This filtered signal has a
high correlation to the respiratory belt signal across each run (Run 1: $R = 0.834$; Run
2: $R = 0.747$; Run 3: $R = 0.830$) indicating successful extraction of the respiration
signal from a MEDIC field map.

This capability offers a synchronized physiological monitoring feature that is inher-
ently time-locked to imaging data. As a result, MEDIC can provide either a redundant
or supplemental means of collecting respiration signals during scanning sessions. This
is especially crucial given the complexities and challenges of capturing respiration
data due to issues like respiratory belt clipping and/or malfunctions. Moreover, the
respiration signal used in MEDIC field maps may be used to improve current data
pre-processing and analysis methods, thereby enhancing data quality.

References

- [1] Haskell MW, Nielsen JF, Noll DC.: Off-Resonance Artifact Correction for
Magnetic Resonance Imaging: A Review. arXiv.
- [2] Brown RW, Cheng YCN, Haacke EM, Thompson MR, Venkatesan R. Magnetic
Resonance Imaging: Physical Principles and Sequence Design. John Wiley &
Sons, Incorporated; 2014.
- [3] Cusack R, Brett M, Osswald K. An Evaluation of the Use of Magnetic Field
Maps to Undistort Echo-Planar Images. Neuroimage. 2003 Jan;18(1):127–142.
- [4] Togo H, Rokicki J, Yoshinaga K, Hisatsune T, Matsuda H, Haga N, et al. Effects
of Field-Map Distortion Correction on Resting State Functional Connectivity
MRI. Serotonin Receptors in Neurobiology. 2017 Dec;11:656.
- [5] Jezard P, Balaban RS. Correction for Geometric Distortion in Echo Planar
Images from B0 Field Variations. Magnetic Resonance in Medicine.
1995;34(1):65–73. <https://doi.org/10.1002/mrm.1910340111>.
- [6] Andersson JLR, Skare S, Ashburner J. How to Correct Susceptibility Distortions
in Spin-Echo Echo-Planar Images: Application to Diffusion Tensor Imaging.
NeuroImage. 2003 Oct;20(2):870–888. [https://doi.org/10.1016/S1053-8119\(03\)00336-7](https://doi.org/10.1016/S1053-8119(03)00336-7).
- [7] Andersson JLR, Graham MS, Drobnjak I, Zhang H, Campbell J. Susceptibility-
Induced Distortion That Varies Due to Motion: Correction in Diffusion MR
without Acquiring Additional Data. NeuroImage. 2018 May;171:277–295. <https://doi.org/10.1016/j.neuroimage.2017.12.040>.

715

- [8] Power JD, Barnes KA, Snyder AZ, Schlaggar BL, Petersen SE. Spurious but
Systematic Correlations in Functional Connectivity MRI Networks Arise from
Subject Motion. *NeuroImage*. 2012 Feb;59(3):2142–2154. <https://doi.org/10.1016/j.neuroimage.2011.10.018>.
- [9] Graham MS, Drobniak I, Jenkinson M, Zhang H. Quantitative Assessment of the
Susceptibility Artefact and Its Interaction with Motion in Diffusion MRI. *PLOS*
ONE. 2017 Oct;12(10):e0185647. <https://doi.org/10.1371/journal.pone.0185647>.
- [10] Makowski C, Lepage M, Evans AC. Head Motion: The Dirty Little Secret of
Neuroimaging in Psychiatry. *Journal of Psychiatry & Neuroscience : JPN*. 2019
Jan;44(1):62–68. <https://doi.org/10.1503/jpn.180022>.
- [11] Kundu P, Inati SJ, Evans JW, Luh WM, Bandettini PA. Differentiating BOLD
and Non-BOLD Signals in fMRI Time Series Using Multi-Echo EPI. *NeuroImage*.
2012 Apr;60(3):1759–1770. <https://doi.org/10.1016/j.neuroimage.2011.12.028>.
- [12] Posse S. Multi-Echo Acquisition. *NeuroImage*. 2012 Aug;62(2):665–671. <https://doi.org/10.1016/j.neuroimage.2011.10.057>.
- [13] Kundu P, Brenowitz ND, Voon V, Worbe Y, Vértés PE, Inati SJ, et al. Integrated
Strategy for Improving Functional Connectivity Mapping Using Multiecho fMRI.
Proceedings of the National Academy of Sciences. 2013 Oct;110(40):16187–16192.
<https://doi.org/10.1073/pnas.1301725110>.
- [14] Kundu P, Voon V, Balchandani P, Lombardo MV, Poser BA, Bandettini PA.
Multi-Echo fMRI: A Review of Applications in fMRI Denoising and Analysis
of BOLD Signals. *NeuroImage*. 2017 Jul;154:59–80. <https://doi.org/10.1016/j.neuroimage.2017.03.033>.

- 739 [15] Lynch CJ, Power JD, Scult MA, Dubin M, Gunning FM, Liston C. Rapid Pre-
740 cision Functional Mapping of Individuals Using Multi-Echo fMRI. *Cell Reports*.
741 2020 Dec;33(12):108540. <https://doi.org/10.1016/j.celrep.2020.108540>.
- 742 [16] Gordon EM, Chauvin RJ, Van AN, Rajesh A, Nielsen A, Newbold DJ,
743 et al. A Somato-Cognitive Action Network Alternates with Effector Regions in
744 Motor Cortex. *Nature*. 2023 May;617(7960):351–359. <https://doi.org/10.1038/s41586-023-05964-2>.
745
- 746 [17] Marek S, Tervo-Clemmens B, Calabro FJ, Montez DF, Kay BP, Hatoum AS,
747 et al. Reproducible Brain-Wide Association Studies Require Thousands of
748 Individuals. *Nature*. 2022 Mar;603(7902):654–660. <https://doi.org/10.1038/s41586-022-04492-9>.
749
- 750 [18] Montez DF, Van AN, Miller RL, Seider NA, Marek S, Zheng A, et al. Using
751 Synthetic MR Images for Distortion Correction. *Developmental Cognitive*
752 *Neuroscience*. 2023 Apr;60:101234. <https://doi.org/10.1016/j.dcn.2023.101234>.
- 753 [19] Fischl B. FreeSurfer. *NeuroImage*. 2012 Aug;62(2):774–781. <https://doi.org/10.1016/j.neuroimage.2012.01.021>.
754
- 755 [20] Greene DJ, Koller JM, Hampton JM, Wesevich V, Van AN, Nguyen AL,
756 et al. Behavioral Interventions for Reducing Head Motion during MRI Scans
757 in Children. *NeuroImage*. 2018 May;171:234–245. <https://doi.org/10.1016/j.neuroimage.2018.01.023>.
758
- 759 [21] Goto M, Abe O, Miyati T, Yamasue H, Gomi T, Takeda T. Head Motion and Cor-
760 rection Methods in Resting-state Functional MRI. *Magnetic resonance in medical*
761 *sciences: MRMS: an official journal of Japan Society of Magnetic Resonance in*
Medicine. 2016;15(2):178–186. <https://doi.org/10.2463/mrms.rev.2015-0060>.

762

- [22] Hausman HK, Hardcastle C, Kraft JN, Evangelista ND, Boutzoukas EM, O'Shea A, et al. The Association between Head Motion during Functional Magnetic Resonance Imaging and Executive Functioning in Older Adults. *Neuroimage: Reports*. 2022 Jun;2(2):100085. <https://doi.org/10.1016/j.ynirp.2022.100085>.
- [23] Weiskopf N, Klose U, Birbaumer N, Mathiak K. Single-Shot Compensation of Image Distortions and BOLD Contrast Optimization Using Multi-Echo EPI for Real-Time fMRI. *NeuroImage*. 2005 Feb;24(4):1068–1079. <https://doi.org/10.1016/j.neuroimage.2004.10.012>.
- [24] Visser E, Poser BA, Barth M, Zwiers MP. Reference-Free Unwarping of EPI Data Using Dynamic off-Resonance Correction with Multiecho Acquisition (DOCMA). *Magnetic Resonance in Medicine*. 2012;68(4):1247–1254. <https://doi.org/10.1002/mrm.24119>.
- [25] Gowland PA, Bowtell R. Theoretical Optimization of Multi-Echo fMRI Data Acquisition. *Physics in Medicine & Biology*. 2007 Mar;52(7):1801. <https://doi.org/10.1088/0031-9155/52/7/003>.
- [26] Dipasquale O, Sethi A, Laganà MM, Baglio F, Baselli G, Kundu P, et al. Comparing Resting State fMRI De-Noiseing Approaches Using Multi- and Single-Echo Acquisitions. *PLoS ONE*. 2017 Mar;12(3):e0173289. <https://doi.org/10.1371/journal.pone.0173289>.
- [27] DuPre E, Salo T, Ahmed Z, Bandettini PA, Bottenhorn KL, Caballero-Gaudes C, et al. TE-dependent Analysis of Multi-Echo fMRI with *tedana*. *Journal of Open Source Software*. 2021 Oct;6(66):3669. <https://doi.org/10.21105/joss.03669>.
- [28] Lynch CJ, Elbau I, Ng T, Ayaz A, Zhu S, Manfredi N, et al.: Expansion of a Frontostriatal Salience Network in Individuals with Depression. *bioRxiv*.

- 787 [29] Siegel JS, Subramanian S, Perry D, Kay B, Gordon E, Laumann T, et al.:
788 Psilocybin Desynchronizes Brain Networks. medRxiv.
- 789 [30] Gordon EM, Laumann TO, Gilmore AW, Newbold DJ, Greene DJ, Berg JJ,
790 et al. Precision Functional Mapping of Individual Human Brains. *Neuron*. 2017
791 Aug;95(4):791–807.e7. <https://doi.org/10.1016/j.neuron.2017.07.011>.
- 792 [31] Laumann TO, Zorumski CF, Dosenbach NUF. Precision Neuroimaging for
793 Localization-Related Psychiatry. *JAMA Psychiatry*. 2023 Aug;80(8):763. <https://doi.org/10.1001/jamapsychiatry.2023.1576>.
794
- 795 [32] Sagar M, Shine JM, Liégeois R, Dosenbach NUF, Fair D. Precision Dynamical
796 Mapping Using Topological Data Analysis Reveals a Hub-like Transition State at
797 Rest. *Nature Communications*. 2022 Aug;13(1):4791. <https://doi.org/10.1038/s41467-022-32381-2>.
798
- 799 [33] Hermosillo RJM, Moore LA, Fezcko E, Dworetzky A, Pines A, Conan G, et al.:
800 A Precision Functional Atlas of Network Probabilities and Individual-Specific
801 Network Topography. bioRxiv.
- 802 [34] Fair DA, Dosenbach NUF, Moore AH, Satterthwaite TD, Milham MP. Devel-
803 opmental Cognitive Neuroscience in the Era of Networks and Big Data:
804 Strengths, Weaknesses, Opportunities, and Threats. *Annual Review of*
805 *Developmental Psychology*. 2021 Dec;3(1):249–275. <https://doi.org/10.1146/annurev-devpsych-121318-085124>.
806
- 807 [35] Zheng A, Montez DF, Marek S, Gilmore AW, Newbold DJ, Laumann TO, et al.
808 Parallel Hippocampal-Parietal Circuits for Self- and Goal-Oriented Processing.
809 *Proceedings of the National Academy of Sciences*. 2021 Aug;118(34):e2101743118.
<https://doi.org/10.1073/pnas.2101743118>.

810

- [36] Newbold DJ, Laumann TO, Hoyt CR, Hampton JM, Montez DF, Raut RV, et al. Plasticity and Spontaneous Activity Pulses in Disused Human Brain Circuits. *Neuron*. 2020 Aug;107(3):580–589.e6. <https://doi.org/10.1016/j.neuron.2020.05.007>.
- [37] Newbold DJ, Dosenbach NU. Tracking Plasticity of Individual Human Brains. *Current Opinion in Behavioral Sciences*. 2021 Aug;40:161–168. <https://doi.org/10.1016/j.cobeha.2021.04.018>.
- [38] Lynch CJ, Elbau IG, Ng TH, Wolk D, Zhu S, Ayaz A, et al. Automated Optimization of TMS Coil Placement for Personalized Functional Network Engagement. *Neuron*. 2022 Oct;110(20):3263–3277.e4. <https://doi.org/10.1016/j.neuron.2022.08.012>.
- [39] Power JD, Silver BM, Silverman MR, Ajodan EL, Bos DJ, Jones RM. Customized Head Molds Reduce Motion during Resting State fMRI Scans. *NeuroImage*. 2019 Apr;189:141–149. <https://doi.org/10.1016/j.neuroimage.2019.01.016>.
- [40] Hollarek M, van Buuren M, Asscheman JS, Cillessen AHN, Koot S, van Lier PAC, et al. Predicting Change in Neural Activity during Social Exclusion in Late Childhood: The Role of Past Peer Experiences. *Social Neuroscience*. 2023 Mar;18(2):65–79. <https://doi.org/10.1080/17470919.2023.2207837>.
- [41] Cohan R, Rafique SA, Stoby KS, Gorbet DJ, Steeves JKE. Continuous and Intermittent Theta Burst Stimulation of Primary Visual Cortex Do Not Modulate Resting State Functional Connectivity: A Sham-controlled Multi-echo fMRI Study. *Brain and Behavior*. 2023 Apr;13(5):e2989. <https://doi.org/10.1002/brb3.2989>.

833

- [42] De Cates AN, Martens MAG, Wright LC, Gibson D, Spitz G, Gould Van Praag CD, et al. 5-HT4 Receptor Agonist Effects on Functional Connectivity in the Human Brain: Implications for Procognitive Action. *Biological Psychiatry: Cognitive Neuroscience and Neuroimaging*. 2023 Apr;p. S245190222300099X. <https://doi.org/10.1016/j.bpsc.2023.03.014>.
- [43] Aruldass AR, Kitzbichler MG, Morgan SE, Lim S, Lynall ME, Turner L, et al. Dysconnectivity of a Brain Functional Network Was Associated with Blood Inflammatory Markers in Depression. *Brain, Behavior, and Immunity*. 2021 Nov;98:299–309. <https://doi.org/10.1016/j.bbi.2021.08.226>.
- [44] Port JD, Pomper MG. Quantification and Minimization of Magnetic Susceptibility Artifacts on GRE Images:. *Journal of Computer Assisted Tomography*. 2000 Nov;24(6):958–964. <https://doi.org/10.1097/00004728-200011000-00024>.
- [45] Cox RW. AFNI: Software for Analysis and Visualization of Functional Magnetic Resonance Neuroimages. *Computers and Biomedical Research, an International Journal*. 1996 Jun;29(3):162–173. <https://doi.org/10.1006/cbmr.1996.0014>.
- [46] Smith SM, Jenkinson M, Woolrich MW, Beckmann CF, Behrens TEJ, Johansen-Berg H, et al. Advances in Functional and Structural MR Image Analysis and Implementation as FSL. *NeuroImage*. 2004 Jan;23:S208–S219. <https://doi.org/10.1016/j.neuroimage.2004.07.051>.
- [47] Avants BB, Tustison N, Johnson H. Advanced Normalization Tools (ANTS);.
- [48] Eckstein K, Dymerska B, Bachrata B, Bogner W, Poljanc K, Trattnig S, et al. Computationally Efficient Combination of Multi-channel Phase Data From Multi-echo Acquisitions (ASPIRE). *Magnetic Resonance in Medicine*. 2018;79(6):2996–3006. <https://doi.org/10.1002/mrm.26963>.

857

- [49] Dymerska B, Eckstein K, Bachrata B, Siow B, Trattinig S, Shmueli K, et al. Phase Unwrapping with a Rapid Opensource Minimum Spanning Tree Algorithm (ROMEO). *Magnetic Resonance in Medicine*. 2021;85(4):2294–2308. <https://doi.org/10.1002/mrm.28563>.
- [50] Eckart C, Young G. The Approximation of One Matrix by Another of Lower Rank. *Psychometrika*. 1936 Sep;1(3):211–218. <https://doi.org/10.1007/BF02288367>.
- [51] McCormick M, Liu X, Ibanez L, Jomier J, Marion C. ITK: Enabling Reproducible Research and Open Science. *Frontiers in Neuroinformatics*. 2014;8.
- [52] Dosenbach NUF, Koller JM, Earl EA, Miranda-Dominguez O, Klein RL, Van AN, et al. Real-Time Motion Analytics during Brain MRI Improve Data Quality and Reduce Costs. *NeuroImage*. 2017 Nov;161:80–93. <https://doi.org/10.1016/j.neuroimage.2017.08.025>.
- [53] Jernigan TL, Brown SA, Dowling GJ. The Adolescent Brain Cognitive Development Study. *Journal of research on adolescence : the official journal of the Society for Research on Adolescence*. 2018 Mar;28(1):154–156. <https://doi.org/10.1111/jora.12374>.
- [54] Snyder AZ, Acevedo H, Koller J.: 4dfp Docs — 4dfp 0.1.0 Documentation. <https://4dfp.readthedocs.io/en/latest/>.
- [55] Fonov VS, Evans AC, McKinstry RC, Almlí CR, Collins DL. Unbiased Non-linear Average Age-Appropriate Brain Templates from Birth to Adulthood. *NeuroImage*. 2009 Jul;47:S102. [https://doi.org/10.1016/S1053-8119\(09\)70884-5](https://doi.org/10.1016/S1053-8119(09)70884-5).
- [56] Fonov V, Evans AC, Botteron K, Almlí CR, McKinstry RC, Collins DL. Unbiased Average Age-Appropriate Atlases for Pediatric Studies. *NeuroImage*. 2011

- 882 Jan;54(1):313–327. <https://doi.org/10.1016/j.neuroimage.2010.07.033>.
- 883 [57] Marcus D, Harwell J, Olsen T, Hodge M, Glasser M, Prior F, et al. Informat-
884 ics and Data Mining Tools and Strategies for the Human Connectome Project.
885 Frontiers in Neuroinformatics. 2011;5.
- 886 [58] Fair DA, Miranda-Dominguez O, Snyder AZ, Perrone A, Earl EA, Van AN, et al.
887 Correction of Respiratory Artifacts in MRI Head Motion Estimates. NeuroImage.
888 2020 Mar;208:116400. <https://doi.org/10.1016/j.neuroimage.2019.116400>.
- 889 [59] Pfeuffer J, Van de Moortele PF, Ugurbil K, Hu X, Glover GH. Correction of
890 Physiologically Induced Global Off-Resonance Effects in Dynamic Echo-Planar
891 and Spiral Functional Imaging. Magnetic Resonance in Medicine. 2002;47(2):344–
353. <https://doi.org/10.1002/mrm.10065>.

892